

Subcortical MRI Volumes in Neuroleptic-Naive and Treated Patients With Schizophrenia

Raquel E. Gur, M.D., Ph.D., Veda Maany, B.A., P. David Mozley, M.D., Charlie Swanson, M.D., Warren Bilker, Ph.D., and Ruben C. Gur, Ph.D.

Objective: This study examined whether subcortical volumes of the basal ganglia and thalamus in schizophrenic patients are related to neuroleptic exposure and symptom severity. **Method:** Basal ganglia substructures and thalamic volumes were measured with magnetic resonance imaging in 96 patients with schizophrenia (50 men and 46 women) and 128 healthy comparison subjects (60 men and 68 women). Twenty-one of the patients were neuroleptic-naive; of the 75 previously treated patients, 48 had received typical neuroleptics only, and 27 had received typical and atypical neuroleptics. The relation of volume measures to treatment status, exposure to neuroleptics, and symptoms was examined. **Results:** The neuroleptic-naive patients did not differ from the healthy comparison subjects in subcortical volumes except for lower thalamic volume. In the neuroleptic-naive group, volumes did not correlate with severity of negative symptoms, but higher volumes in both the thalamus and the putamen were associated with more severe positive symptoms. The previously treated group showed higher volumes in the putamen and globus pallidus than the healthy comparison subjects and the neuroleptic-naive patients. In the treated group, a higher dose of a typical neuroleptic was associated with higher caudate, putamen, and thalamus volumes, whereas a higher dose of an atypical neuroleptic was associated only with higher thalamic volume. Higher subcortical volumes were mildly associated with greater severity of both negative and positive symptoms. **Conclusions:** Increased subcortical volumes in treated schizophrenic patients seem to be medication-induced hypertrophy. This hypertrophy could reflect structural adaptation to receptor blockade and may moderate the effects of neuroleptic treatment.

(Am J Psychiatry 1998; 155:1711-1717)

Neuropathological and neuroimaging studies have examined cortical and subcortical aberrations in schizophrenia (1-6). The role of the basal ganglia-thalamocortical loop in modulating multiple functional domains has been substantiated in research on animals and humans (7-10). Interest in the potential role of basal ganglia pathology in schizophrenia has been spurred by the recognition that the basal ganglia regulate not only motor behavior but also aspects of cognitive and limbic behavior (11-13). Extensive connections of thalamic nuclei with cortical and sub-

cortical regions buttress their role in gating the cerebral cortex (14), but few neuroanatomic studies in schizophrenia have examined the thalamus (1-4).

Magnetic resonance imaging (MRI) complements neuropathological investigations of brain structure. While most MRI studies of cortical structures have reported decreased volume in schizophrenic patients, some studies of the basal ganglia noted increased volume in the putamen, globus pallidus (6, 15, 16), and caudate (17). These studies included chronic patients treated with neuroleptics, which may be associated with striatal activation, neuronal hypertrophy, and synaptic adaptation (18, 19). However, the association of early onset and lenticular hypertrophy has also been interpreted as supporting a neurodevelopmental model of schizophrenia (15), which attributes enlarged subcortical structures to decreased pruning (20). A longitudinal study of 29 first-episode patients and 10 comparison subjects, followed for 18 months, reported an increase in caudate volume in the patients relative to

Received Feb. 11, 1998; revision received June 29, 1998; accepted July 7, 1998. From the Mental Health Clinical Research Center, Neuropsychiatry Section, Department of Psychiatry, University of Pennsylvania School of Medicine. Address reprint requests to Dr. Raquel E. Gur, Neuropsychiatry Section, University of Pennsylvania Medical Center, 10th Floor, Gates Bldg., Philadelphia, PA 19104.

Supported by grants MH-42191, MH-43880, and MH-01336 from NIMH and grant RR-00040 from NIH.

TABLE 1. Characteristics of Neuroleptic-Naive and Previously Treated Schizophrenic Patients and Healthy Comparison Subjects in an MRI Study of Subcortical Volumes

Variable	Schizophrenic Patients (N=96)				Comparison Subjects (N=128)	
	Neuroleptic-Naive (N=21)		Previously Treated (N=75)		Mean	SD
	Mean	SD	Mean	SD		
Age (years)	28.9	11.3	30.9	8.7	27.6	8.6
Parents' education level (years)	13.1	3.5	12.2	2.7	11.5	2.6
Subjects' education level (years) ^a	13.4	3.2	12.7	1.9	15.1	2.1
Age at onset (years)	24.6	7.4	22.5	7.1		
SANS global rating	1.75	1.15	2.17	1.10		
SAPS global rating	1.76	0.85	2.08	0.91		

^a Significant difference between patients and comparison subjects ($t=7.60$, $df=222$, $p<0.0001$).

the comparison subjects (21). This was associated with younger age and higher exposure to neuroleptics before the study. In a study that used an image averaging technique (4), thalamic abnormalities were reported in 39 male patients—most of whom were treated with neuroleptics for several years—compared with 47 healthy men; consistent with other findings (22, 23), the thalamus was smaller in the patients. An assessment of first-episode neuroleptic-naive patients would help clarify treatment effects.

To permit a comprehensive assessment of interconnected subcortical structures implicated in the pathophysiology of schizophrenia, we evaluated both basal ganglia regions and the thalamus. We compared a group of neuroleptic-naive patients with patients treated with typical and atypical neuroleptics, enabling an initial investigation of relations between volume, symptoms, and type of medication.

METHOD

The study participants were 96 patients (54 inpatients and 42 outpatients) and 128 healthy comparison subjects from the schizophrenia Mental Health Clinical Research Center at the University of Pennsylvania. The patients had a DSM-IV diagnosis of schizophrenia (24) established by procedures detailed previously (25). Those with schizophreniform disorder at study entry met the criteria for schizophrenia at follow-up. The healthy comparison subjects also underwent standard evaluations (26, 27). There were 21 neuroleptic-naive patients (13 men and eight women) and 75 previously treated patients (37 men and 38 women). The groups did not differ in age or parental education, but as expected, the patients had a lower level of education (table 1). The mean ages at onset of illness for the neuroleptic-naive and previously treated patients were not significantly different. There were five, 11, and five left-handers in the neuroleptic-naive, previously treated, and healthy comparison groups, respectively. After complete description of the study, written informed consent was obtained from each subject.

Clinical Measures

Rating scales. Evaluations were conducted by trained investigators with established procedures (intraclass correlation coefficient [ICC] >0.85) (25). The patients' symptoms were rated on the Scale for the Assessment of Negative Symptoms (SANS) (28) and the Scale for the Assessment of Positive Symptoms (SAPS) (29). The groups did not differ on the averaged global ratings of the SANS or the SAPS (table 1) and manifested mild symptoms.

Medications. A medication record documented for each subject the duration and doses of psychotropics before he or she entered research center protocols (30, 31). Information from records, caregiv-

ers, and patients was updated at 6-month intervals. Therapeutic interventions were clinically based, starting with typical neuroleptics and introducing atypical neuroleptics as indicated. Compliance was assessed by monitoring ingestion, supply, and visits but not blood levels. Total lifetime dose was quantified in chlorpromazine-equivalent units in milligrams per kilogram of body weight (32).

Forty-eight patients had been treated with typical neuroleptics only (haloperidol, N=28; haloperidol decanoate, N=8; loxapine, N=6; thioridazine, N=8; molindone, N=3; thiothixene, N=12; fluphenazine, N=4; fluphenazine decanoate, N=4; trifluoperazine, N=9; perphenazine, N=7; chlorpromazine, N=8). The number of patients taking various medications exceeds 48 because patients had taken several medications over the course of their illness. The mean duration of treatment was 1307.2 days (SD=1375.9, range=2–5954), and the mean drug dose was 407.1 chlorpromazine-equivalent units per day (SD=25.3, range=6.5–1095.1). Twenty-two patients had been treated with typical and then atypical neuroleptics. The typical neuroleptics were haloperidol (N=20), haloperidol decanoate (N=1), loxapine (N=7), thioridazine (N=6), molindone (N=3), thiothixene (N=5), fluphenazine (N=7), fluphenazine decanoate (N=4), trifluoperazine (N=13), perphenazine (N=8), and chlorpromazine (N=7). The mean duration of treatment with typical neuroleptics was 1259.6 days (SD=1371.7, range=1–4238), and the mean dose was 720.4 chlorpromazine-equivalent units per day (SD=936.0, range=58.2–3723.5). The atypical neuroleptics included clozapine (N=15) and risperidone (N=14). The mean duration of treatment with the atypical neuroleptics was 383.4 days (SD=492.8, range=5–1601), and the mean dose was 334.1 chlorpromazine-equivalent units (SD=286.3, range=4.0–919.9). Five patients were treated only with an atypical neuroleptic, risperidone. The mean treatment duration was 70.4 days (SD=66.6, range=1–153), and the mean dose was 272.5 chlorpromazine-equivalent units (SD=90.6, range=150.0–400.0).

MRI Measurements

Acquisition. Scans were acquired on a GE Signa 1.5-T scanner (Milwaukee, Wis.) with uniform protocol and software. MRIs (spoiled GRASS pulse sequence, flip angle=35°, TR=35 msec, TE=6 msec, field of view=24 cm, number of excitations=1) of 1-mm slice thickness were realigned into a standardized transaxial plane along the anterior commissure-posterior commissure axis. Three-dimensional display and cutting options derive sagittal and coronal images perpendicular to these transaxial slices without affecting image quality for purposes of region drawing.

Volumetric measures. A segmentation algorithm (33, 34) used values of pixels within operator-defined regions of interest, and volumetric calculations in milliliters for the caudate, putamen, globus pallidus, and thalamus were performed. The borders of the structures were drawn by two investigators (P.D.M. and V.M.) on the basis of a neuroanatomy atlas and input from a neuroradiologist according to procedures standardized in our laboratory. The reliability (ICC) for 10 random cases (five patients and five comparison subjects) analyzed independently, without previous exposure to these scans, was as follows: for the caudate, 0.98; putamen, 0.99; globus pallidus, 0.94; thalamus, 0.99. The scans were blinded and mixed, and all analysis was completed by one researcher (V.M.).

The ing the size. O distinc kept on the glol on axia head ar lidus, a tation a the line: of the n The hea mass of cles bou sule and began in of the th visible, j caudate visualize confluen fined as anterior : cumbens fined as t sules. Th was dete white ma gray mat noted by : putamen Boundari third veni pixels me Region tr

FIGURE 1. Regions Defined in an MRI Study of Subcortical Volumes in Patients With Schizophrenia^a

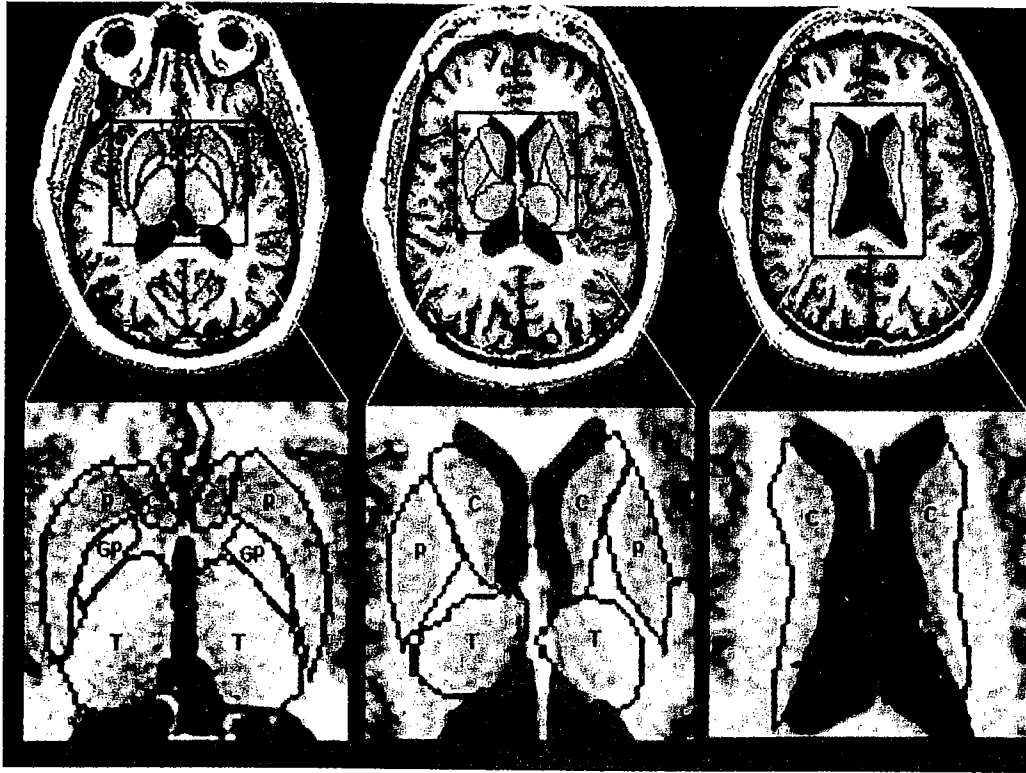

^a C=caudate, P=putamen, GP=globus pallidus, T=thalamus.

The procedure of placing the regions of interest began by displaying the transaxial images at a magnification factor of 0.89 of actual size. Operators could enlarge scans 16 or more times to view pixels distinctly around small structures such as the thalamostriate vein, kept outside the caudate. The delineation between the putamen and the globus pallidus and the boundaries for the thalamus were clearer on axial than on coronal images. Boundaries were drawn around the head and body of the caudate nucleus, the putamen, the globus pallidus, and the thalamus on full gray scale images. After the segmentation algorithm was allowed to find the true edge of each nucleus, the lines were drawn at least two pixels from the gray matter edges of the nuclei in the white matter tracts surrounding them (figure 1). The head of the caudate was defined in the transaxial plane as the mass of gray matter comprising the lateral walls of the lateral ventricles bounded inferolaterally by the anterior limb of the internal capsule and superolaterally by the external capsule. Region placement began inferiorly when the operator could see the most inferior aspect of the third ventricle and when the chiasmatic cistern was no longer visible, just above the amygdala. The boundary for the head of the caudate continued superiorly until the thalamus could no longer be visualized, and the anterior horn of the lateral ventricles became confluent with the posterior horn. The body of the caudate was defined as the portion above the thalamus after the confluence of the anterior and posterior horns of the lateral ventricles. The nucleus accumbens was included as caudate. The lenticular nucleus was defined as the gray matter bounded by the internal and external capsules. The boundary between the putamen and the globus pallidus was determined by two methods. First, when possible, a strip of white matter was identified between the crisscrossing by fingers of gray matter between the two regions; second, the boundary was noted by the difference in color between the two structures, since the putamen always appeared darker with this acquisition protocol. Boundaries for the globus pallidus began inferiorly at the level of the third ventricle. They extended superiorly until no more gray matter pixels medial to the boundary for the putamen could be detected. Region tracing for the putamen extended superiorly until the thala-

mus disappeared and the body of the caudate became continuous with the tail. The thalamus was defined as the portion of gray matter bounded medially and posteriorly by the walls of the third ventricle, laterally by the internal capsule, and anteriorly by the fornix and genu of the internal capsule. Region placement began inferiorly above the inferior colliculi when the posterior commissure was no longer visible and ended when the third ventricle merged with the posterior horns and the caudate body appeared. A switch from the full gray scale display to a segmentation map was used to verify that no more gray matter pixels were present when a specific region was no longer identified on the nonsegmented MRI.

Data Analysis

The volumes of the caudate, putamen, globus pallidus, and thalamus were the dependent measures in a group (neuroleptic-naïve patients, previously treated patients, healthy comparison subjects)-by-region multivariate analysis of covariance (MANCOVA), with cranial volume as a covariate. Use of this covariate is necessitated by the differences in cranial volume between the sexes and between diagnostic groups. Significant interactions between group and region were decomposed by contrasting each patient subgroup with the healthy comparison group by means of univariate ANCOVAs for each region. The association of volume with medication dose and with treatment duration was examined by correlating volumes with total lifetime dose in chlorpromazine-equivalent units and days of treatment. There were seven patients for whom dose was unavailable for some epochs; they were excluded from the correlational analysis. Because of the sample size, the group of previously treated patients was subdivided for the correlational analysis into 1) the patients treated with typical neuroleptics only (N=44) and 2) the patients treated with typical neuroleptics (N=19) combined with the patients treated with atypical neuroleptics only (N=5). Of the seven patients with missing data, four took typical neuroleptics only, and three were from the combined group. We repeated the analysis including the subjects with missing data by using

TABLE 2. Volumes of Cortical and Subcortical Brain Regions in Male and Female Schizophrenic Patients and Healthy Comparison Subjects

Region	Volume (ml)							
	Men				Women			
	Comparison Subjects (N=60)		Schizophrenic Patients (N=50)		Comparison Subjects (N=68)		Schizophrenic Patients (N=46)	
	Mean	SD	Mean	SD	Mean	SD	Mean	SD
Cranium	1366.4	110.1	1320.9 ^a	109.9	1188.3 ^b	98.5	1187.9 ^c	96.3
Brain	1249.3	109.0	1200.3	101.5	1089.1	81.1	1074.0	83.7
CSF	117.0	41.7	120.6	36.9	99.2	37.4	113.9	36.2
Sulci	103.6	39.5	104.0	32.4	87.1	34.3	95.4	30.5
Ventricles	13.5	5.1	16.1	6.8	12.1	4.5	17.6	9.0
Caudate	10.5	1.1	10.2	1.1	9.8	1.1	9.4	1.7
Putamen	9.9	1.9	10.0	1.9	8.6	1.7	9.2	2.1
Globus pallidus	1.1	0.4	1.1	0.5	0.9	0.3	1.2	0.5
Thalamus	10.4	2.8	9.8	2.7	9.3	2.0	9.9	2.6

^a Significantly lower than the volume for the male comparison subjects ($t=2.17$, $df=107$, $p=0.03$).

^b Significantly lower than the volume for the male comparison subjects ($t=9.66$, $df=126$, $p<0.001$).

^c Significantly lower than the volume for the male patients ($t=6.19$, $df=92$, $p<0.001$).

FIGURE 2. Mean Volumes and Percent Laterality of Volumes in the Caudate, Putamen, Thalamus, and Globus Pallidus in Healthy Comparison Subjects and Neuroleptic-Naive and Previously Treated Schizophrenic Patients

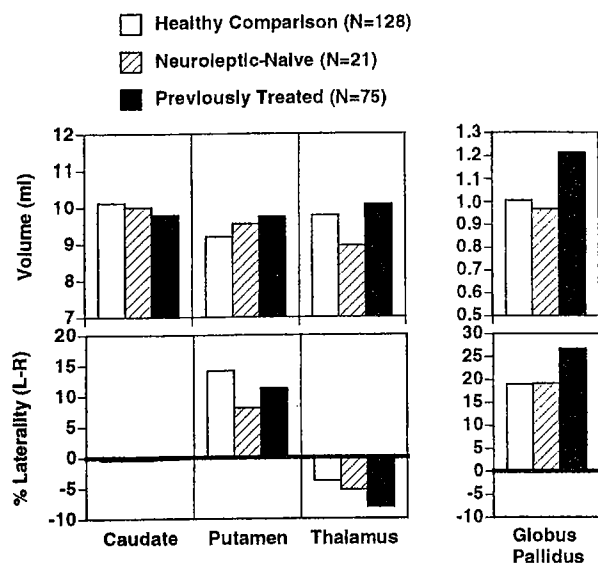

an estimated average daily dose or excluding missing epochs. The correlations between dose and volume were similar with all approaches, and so we report here the results of the more conservative elimination of subjects with missing data.

RESULTS

The volumes of brain compartments and subcortical regions are presented in table 2. Cranial volume was lower in the male patients than in the healthy comparison men; among the women it was lower relative to the men in both the patients and the healthy comparison subjects.

The MANCOVAs comparing patient subgroups (neuroleptic-naive and previously treated patients)

with healthy comparison subjects on the four subcortical regions showed a main effect of group (Hotelling-Lawley trace $T=0.17$; $F=2.26$, $df=16$, 424 , $p=0.003$), a main effect of region ($T=0.17$; $F=12.15$, $df=3$, 218 , $p<0.0001$), and a group-by-region interaction ($T=0.09$; $F=3.19$, $df=6$, 434 , $p=0.004$). There was a hemisphere-by-region interaction ($T=0.04$; $F=2.83$, $df=3$, 218 , $p=0.04$) and a group-by-hemisphere-by-region interaction ($T=0.06$; $F=2.11$, $df=6$, 434 , $p=0.05$). The follow-up MANCOVAs comparing the neuroleptic-naive patients with the healthy subjects on the significant interactions showed only a marginal group-by-region interaction ($T=0.05$; $F=2.50$, $df=3$, 144 , $p=0.06$). The group-by-hemisphere-by-region interaction was not significant. On the other hand, the MANCOVA contrasting the previously treated patients with the healthy comparison subjects showed both a group-by-region interaction ($T=0.07$; $F=4.52$, $df=3$, 198 , $p=0.004$) and a group-by-hemisphere-by-region interaction ($T=0.06$; $F=4.00$, $df=3$, 198 , $p=0.008$). These effects are illustrated in figure 2. As can be seen, the neuroleptic-naive group did not differ from the healthy comparison group except for a trend for lower thalamic volume ($F=3.08$, $df=1$, 148 , $p=0.08$). On the other hand, the previously treated group showed higher volumes for the putamen ($F=4.86$, $df=1$, 202 , $p=0.03$) and globus pallidus ($F=12.58$, $df=1$, 202 , $p=0.0005$) (upper graphs of figure 2). The interaction with hemisphere reflects the increased left hemispheric globus pallidus volume in treated patients (lower right-most graph).

Correlations With Medication Dose

The correlations of subcortical volumes with total lifetime medication dose in chlorpromazine-equivalent units are shown in table 3. For patients treated with typical neuroleptics only, higher dose was associated with bilaterally higher caudate and thalamic volumes and higher left putamen volume. For the patients

treated with typical and atypical neuroleptics, a higher dose of a typical neuroleptic was associated with bilaterally higher volume of the thalamus and higher volume of the left putamen and globus pallidus. Only thalamic volume was correlated with dose of atypical neuroleptics. The correlations with duration of treatment were similar but lower. Partial correlations, when age, age at onset, and duration of illness were removed, remained significant.

Correlations With Severity of Symptoms

The correlations of subcortical volumes with severity of global positive and negative symptoms were generally positive: higher volumes were associated with greater severity. For the neuroleptic-naive group, subcortical volumes were not correlated with severity of negative symptoms, but higher volumes of the thalamus and putamen were associated with more severe positive symptoms ($r=0.50$, $df=19$, $p=0.02$, and $r=0.53$, $df=19$, $p=0.01$, respectively). This association was evident for hallucinations (caudate $r=0.44$, $df=19$, $p=0.04$; putamen $r=0.58$, $df=19$, $p<0.01$; thalamus $r=0.45$, $df=19$, $p=0.04$) and bizarre behavior (putamen $r=0.51$, $df=19$, $p=0.01$). For previously treated patients, higher subcortical volumes were associated with greater severity of both negative and positive symptoms. These correlations were small but significant for negative symptoms with volumes of the caudate ($r=0.29$, $df=73$, $p=0.01$) and putamen ($r=0.20$, $df=73$, $p=0.05$) and for positive symptoms with the putamen ($r=0.23$, $df=73$, $p=0.02$) and globus pallidus ($r=0.22$, $df=73$, $p=0.05$). Examination of subcategories of symptoms did not point to more specific links. These correlations were not attenuated by removing medication dose, duration of treatment, current age, age at onset, or duration of illness in partial correlations.

DISCUSSION

This study may help address the origins of subcortical hypertrophy reported in patients with schizophrenia by comparing patients never exposed to neuroleptics with treated patients. Differences between groups and correlations between subcortical volumes and dose of medication indicate that exposure to neuroleptics is associated with hypertrophy. The only region that differed between healthy comparison subjects and neuroleptic-naive patients was the thalamus, which was smaller in the patients. While this effect was only marginal in the present study according to a two-tailed test, it does replicate earlier findings of reduced thalamic volume in schizophrenia (4, 22, 23). Thus, there is some convergence of evidence from neuropathological and neuroimaging studies that suggests thalamic abnormalities in schizophrenia (1-4). This could provide neurobiological substrates for a range of behavioral deficits related to gating that are associated with thalamic and thalamocortical circuitry (35, 36).

TABLE 3. Correlations of Doses of Typical and Atypical Neuroleptics With Subcortical Volumes in Schizophrenic Patients Who Received Only Typical Neuroleptics and Those Who Received Atypical or Both Typical and Atypical Neuroleptics^a

Regional Volume	Correlation (r) With Dose		
	For Patients Receiving Typical Neuroleptics Only (N=44)	For Patients Taking Typical and Atypical Neuroleptics (N=24)	
		Typical	Atypical
Caudate			
Left	0.38**	0.21	0.09
Right	0.34*	0.10	0.03
Putamen			
Left	0.36**	0.37*	0.06
Right	0.26	0.32	0.07
Globus pallidus			
Left	0.08	0.46**	0.31
Right	0.04	0.31	0.24
Thalamus			
Left	0.55**	0.75**	0.60**
Right	0.36*	0.62**	0.59**

^a Four patients from the typical neuroleptics only group and three from the combined typical and atypical neuroleptics group were excluded because of some missing data on dose.

* $p<0.05$. ** $p<0.01$.

Across subcortical regions, with the exception of the caudate, it appears that patients treated with neuroleptics show hypertrophy relative to their neuroleptic-naive counterparts and to healthy comparison subjects. The suggestion that increased subcortical volume is related to exposure to neuroleptics is further strengthened by the positive correlations between medication dose and volumes. Note that for patients treated with typical neuroleptics only, correlations were evident also in the caudate. Little is known from neuroimaging research about the effects of neuroleptics on brain volume. There are preliminary data suggesting that anti-psychotics may be related to volume changes in both subcortical regions (21, 37, 38) and cortical regions (31). DeLisi et al. (38) observed larger caudate and lenticular nuclei volumes in chronic patients than in first-episode patients. In a longitudinal study, Chakos et al. (21) reported a 5.7% increase in caudate nuclei in first-episode patients taking typical neuroleptics. Reversal of caudate volume increase was seen in patients who were switched to clozapine in comparison with those who continued to take typical neuroleptics (37). In a longitudinal design, we found that in first-episode patients, a greater rate of reduction in frontal and temporal lobe volumes was associated with improvement of delusions and thought disorder and a higher dose of typical neuroleptics (31). It is noteworthy that in the present study, the dose of atypical neuroleptics is associated with bilaterally higher volumes only in the thalamus. This perhaps is related to differences in mode of action.

Morphometric MRI studies that examined cortical regions of interest have generally reported an association between decreased parenchymal volume and greater symptom severity (39, 40). We found small but

